Diagnostic Pathology



Review Open Access

Adamantinoma: A clinicopathological review and update

Deepali Jain*¹, Vijay K Jain², Rakesh K Vasishta³, Prabhat Ranjan³ and Yashwant Kumar³

Address: ¹Department of Pathology, Maulana Azad Medical College New Delhi, India, ²Department of Orthopedics Dr Ram Manohar Lohia Hospital, New Delhi, India and ³Department of Histopathology, Post Graduate Institute of Medical Education and Research, Chandigarh, India

Email: Deepali Jain* - deepalijain76@gmail.com; Vijay K Jain - drvijay_ortho@yahoo.com; Rakesh K Vasishta - r_vasishta@yahoo.com; Prabhat Ranjan - prabhatdrranjan@yahoo.co.in; Yashwant Kumar - yashwantk74@yahoo.com

* Corresponding author

Published: 15 February 2008

Diagnostic Pathology 2008, 3:8 doi:10.1186/1746-1596-3-8

This article is available from: http://www.diagnosticpathology.org/content/3/1/8

© 2008 Jain et al; licensee BioMed Central Ltd.

This is an Open Access article distributed under the terms of the Creative Commons Attribution License (http://creativecommons.org/licenses/by/2.0), which permits unrestricted use, distribution, and reproduction in any medium, provided the original work is properly cited.

Received: I October 2007 Accepted: I5 February 2008

Abstract

Adamantinoma is a primary low-grade, malignant bone tumor that is predominantly located in the mid-portion of the tibia. The etiology of the tumor is still a matter of debate. The initial symptoms of adamantinoma are often indolent and nonspecific and depend on location and extent of the disease. Histologically, classic adamantinoma is a biphasic tumor characterized by epithelial and osteofibrous components that may be intermingled with each other in various proportions and differentiating patterns. To assure the histological diagnosis, pathologists should employ immunohistochemistry for demonstrating the sometimes sparse epithelial cell nests when the radiological features are suggestive of adamantinoma. There is paucity of compiled data over adamantinoma in the literature, hence authors tried to make a comprehensive review which must be of use to beginners and trained pathologists. Our objective is to further define the clinicoradiologic features and pathologic spectra of adamantinoma.

Background

Adamantinoma is a primary low-grade, malignant bone tumor, of unknown histogenesis. However recent opinion seems to suggest that adamantinoma is a tumor of epithelial origin, based on ultrastructural and immunohistochemical studies [1]. The tumor is located predominantly in the mid-portion of the tibia. The cases do occur simultaneously in tibia and in adjacent fibula or may occur in fibula with out involvement of tibia. It is a rare neoplasm, comprise only 0.1–0.5% of all primary bone tumors [2]. The first reported example is attributed to Maier in 1900 [3]. In 1913, Fischer [4] named the lesion "primary adamantinoma of the tibia" because of its striking histologic resemblance to the jaw "adamantinoma" (ameloblastoma). In 1951, Schulenberg [5] suggested a unifying his-

togenetic concept for the adamantinomas of the appendicular skeleton.

Origin

In the past there has been much speculation about the origin of adamantinoma. Several hypotheses have been proposed for its histogenesis [4,6-22] (Table 1). Fischer [4] has suggested congenital implantation of epithelial cells whilst Ryrie [6] and Dockerty and Meyerding [7] favoured traumatic implantation. These suggestions have been criticized by Lederer and Sinclair [9], and Naji [10], who suggested a synovial origin. Although vascularity is not a striking feature of this tumor, at times these tumors can be very vascular, and it is the vascularity which is responsible for the fact that some authors regard these tumors as angioblastomas [11-14]. The etiology of the tumors is still

Table I: Theories of origin of Adamantinoma

Theory	Authors, year
I. Fetal crest	Fischer, 1913 [4]
2. Basal cell lineage, Trauma	Ryrie, 1932 [6]
3. Implantation	Dockerty and Meyerding, 1942 [7]
4. Unknown	Baker et al, 1954 [8]
5. Synovial cell like	Lederer and Sinclair, 1954 [9], Naji et al 1964 [10]
6. Angioblastic	Changus et al, 1957, Elliot 1962, Llombart bosch and Ortuno-pacheco, 1978, Reed, 1982 [11-14]
7. Mesenchymal	Vinogradova, 1969 [15]
8. Dermal inclusion	Lichtenstein, 1977 [16]
9. Epithelial cell	Jaffe, 1958, Saacebra et al, 1968, Rosai and Pincus,1982, Ishida et al,1992, Hazelbag et al, 1993, Jundt et al, 1995 [17-22]

a matter of debate but the most widely adopted theory is that of displacement of basal epithelium of skin during embryological development and is supported by the predominant involvement of anterior tibia, where enchondrally formed bone is closest to the skin surface [2]. It seems to suggest that adamantinoma is a tumor of epithelial origin. Based on ultrastructural and immunohistochemical studies, the tumor cells show strong positive staining with pan-cytokeratin antibody immunohistochemically [19] and by electron microscopy the cells have epithelial characteristics such as basal lamina, desmosomes, gap junctions, epithelial specific keratin and extracellular composition similar to epithelial tissue [23]. The possible relationship of adamantinoma to osteofibrous dysplasia is the subject of conflicting discussions and the potential link has implications for the diagnosis, prognosis, and treatment [2,24].

Clinical features

Adamantinoma mostly occurs in the second to fifth decade. The median patient age is 25 to 35 years, with a range from 2 years to 86 years. It is slightly more common in men than women, with a ratio of 5:4 [25]. It rarely occurs in children with only a total of 119 pediatric patients, 65 boys and 54 girls reported in the medical literature searched in Pubmed-listed journals and Google [1,26].

The tumor has a striking predilection for the long bones (97 percent of cases) and, specifically, the tibia (80 to 85 percent of cases), represents the most characteristic clinical feature of this tumor. In 10 to 15%, the lesion is also found in the ipsilateral fibula [27]. Statistically, the tumor remains unusually prevalent in the tibia, but all other major limb bones have been involved, and involvement of several short bones rarely has been reported [28]. Other bones that are involved, in order of decreasing frequency, include the humerus [29], ulna [30], femur [31], fibula [8], radius [32], innominate bones [33], ribs [34], spine[35] and rarely small bones of the hand and foot [36]. There have been only six cases of spinal adamantinoma reported [35]. There are extremely rare reports of

adamantinomas arising exclusively from the pretibial soft tissues without any bony involvement [37,38].

The initial symptoms of adamantinoma are often indolent and nonspecific and depend on location and extent of the disease. The onset is insidious and its course shows a slow, progressive character. The patient often tolerates symptoms for many years before seeking medical attention. A history of significant trauma has been noted in about 60% of 200 cases reviewed by Moon and Mori [25]. Most patients present with swelling with or without pain. The patient may presents with bowing deformity of the tibia due to involvement of anterior tibial surface. Pathological fracture may be present in as many as 23% of the patients [39]. There have been two case reports of paraneoplastic hypercalcemia associated with tibial adamantinoma and pulmonary metastasis [40,41]. Spinal lesions may be manifested by neurologic symptoms in addition to pain [35].

Radiology

Radiographically adamantinoma of bone displays features that are somewhat characteristic and help in establishment of presumptive diagnosis because of tumor's classic location and appearance. In the tibia, it usually appears as a central or eccentric, multilocular because of the sclerotic margins of overlapping radiolucencies, slightly expansile, sharply or poorly delineated osteolytic lesion. As previously stated, in long bones it is found in the diaphyseal location although metaphyseal extension of lesions or isolated involvement of a metaphysis is seen occasionally. The metaphyseal involvement makes the diagnosis more challenging because other tumors have to be considered in the differential diagnosis. The lesions are well-circumscribed involving anterior tibial cortex, with septations and peripheral sclerosis. Multifocality in the same bone is regularly observed. These multifocal radiolucencies surrounded by ring-shaped densities producing the characteristic "soap-bubble" appearance. The lesion is commonly intra-cortical, but may destroy cortex and invade the extracortical soft tissues in about 15% of cases

[1]. The entire lesion may have a prominent sclerotic margin indicative of slow growth. The periosteal reaction is variable from minimal to prominent [23].

Radiologically, the differential diagnosis of adamantinoma should include osteofibrous dysplasia and fibrous dysplasia. Distinguishing osteofibrous dysplasia and fibrous dysplasia from adamantinoma may be difficult; however, diaphyseal location, involvement of the anterior cortical bone with extension toward the bone marrow, single or multiple nodular lesions in one or more foci, and intense and homogeneous enhancement may contribute to the diagnosis of adamantinoma. OFD is specifically located in the cortex without involvement of the medullary canal [42].

Computed Tomography (CT) and Magnetic Resonance Imaging (MRI) have been used to study the lesions of adamantinoma and usually the findings are not specific. CT scan shows the cortical involvement and the soft tissue extension when it exist. However, does not show the intraosseous extension of the tumour. CT does play a role in detecting pulmonary metastases and as such plays a role in the routine work-up [1].

MRI is pivotal for precise locoregional staging, especially for depiction of distant cortical foci, soft tissue, and intramedullary extension and thus is useful for determining tumor-free margins and strategies for reconstructive surgery. Van der Woude et al described two morphological patterns on MR imaging: a solitary lobulated focus versus a pattern of multiple small nodules in one or more foci. If MRI scanning is used to study adamantinomas, the tumors demonstrate low signal intensity on T1-weighted spin echo images and high signal on T2-weighted images. Because these appearances are also typical of most tumors, these findings are nonspecific [43].

Use of nuclear medicine to study adamantinomas is a relatively new undertaking. The following findings correspond to adamantinomatous lesions: increased blood flow in the region of the tumor, increased blood pooling, and increased accumulation of technetium-99m methylene diphosphate in the area of the tumor. In addition,

bone scan may show a coexisting fibular involvement [44].

Pathology

Histologically, the classic adamantinoma is a biphasic tumor and characterized by epithelial and osteofibrous components that may be intermingled with each other in various proportions and differentiating patterns. Adamantinoma is classified into 2 distinct types: classic and differentiated. Classic adamantinoma usually occurs in patients older than 20 years, whereas differentiated adamantinoma (Osteofibrous dysplasia (OFD) – like/regressive/juvenile/intracortical adamantinoma) occurs almost exclusively in patients younger than 20 years [45]. In addition, the two subtypes of adamantinoma have distinct radiographic and histologic differences (Table 2).

Classic adamantinoma is in general characterized by admixture of both epithelial and osteofibrous components that are associated with various proportions and differentiation patterns. OFD-like adamantinoma is characterized by predominance of osteofibrous tissues, in which small groups of epithelial cells are only detected by careful search or immunohistochemistry.

Gross appearance

The appearance varies but most often the tumor is yellow gray or grayish white and fleshy or firm in consistency. Some OFD like adamantinomas are more solid because of the presence of relatively large bone forming areas. Occasionally tumors show macroscopic cysts range from a few millimeters to centimeters in diameter. These cystic spaces contain a straw colored or blood like fluid on gross examination [46].

Microscopic examination

The neoplastic cells of the classic adamantinoma range from small to large in size with finely dispersed chromatin and an overall bland appearance. A few cases from a large series have exhibited nuclear atypia. Mitotic figures are usually infrequent, most reporting 0–2 mitoses per 10 high power fields [27,47]. Several patterns of growth have been described such as tubular, basaloid, squamous, spindle-cell, and osteofibrous dysplasia-like variant. In classic adamantinomas, the most common form consists of solid

Table 2: Classification of Adamantinoma

Features	Classic	Differentiated
Age	More than 20 years, Adults	Less than 20 years, Children
Radiology	Soft tissue or intramedullary involvement regularly observed	Intra cortical location indistinguishable from OFD
Histopathology	Admixture of both epithelial and osteofibrous component, most commonly solid nests of basaloid cells	OFD like pattern lacks conspicuous nests and masses of epithelial cells. Scattered positivity of epithelial elements for cytokeratin
Behavior	Aggressive clinical course	Relatively benign

nests of basaloid cells (Fig 1 &2). Tubular adamantinomas are consisted of narrow cords of epithelial cells with central discohesion resulting in a vascular or glandular appearance. In the basaloid variant, the epithelial cells exhibit solid nests of basaloid cells with distinctive peripheral palisading. The squamous variant with or without keratinization may resemble well differentiated squamous cell carcinoma. The spindled form shows uniform spindling with presence of clefts lined by epithelial cells. The histologic features of differentiated adamantinoma are predominantly characterized by a pattern of osteofibrous dysplasia [45].

Foci of calcification [48], giant cells [8], xanthoma and spindle cells [49] have all been also described in adamantinoma. Sarcomatous dedifferentiation of the epithelial component has been described by Hazelbag et al [50]. In addition a rhabdoid variant of differentiated adamantinoma has been reported by Povysil et al [51].

Relationship between adamantinoma and OFD

It has been postulated that the predominance of an osteofibrous dysplasia-like pattern in differentiated adamantinoma is the result of a secondary reparative process overgrowing matured and regressing tumor tissue. It is possible that this process may lead to the total elimination of recognizable tumor cells from the lesion. Therefore, osteofibrous dysplasia, which has a similar anatomic location, age distribution, and radiologic appearance as differentiated adamantinoma, may, in some cases, represent the evolution of an underlying adamantinoma. Analysis suggests that long bone adamantinoma could be

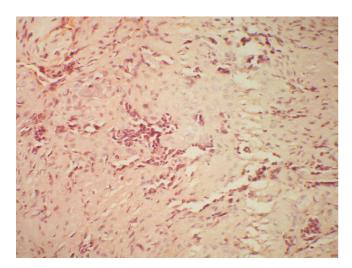

Figure I
An adult female presented with pain in the right
lower leg. On imaging, a cortical lytic lesion was seen in the
lower end of tibia. Photomicrograph to show solid nests of
basaloid cells embedded in a fibrous stroma H & E × 400.

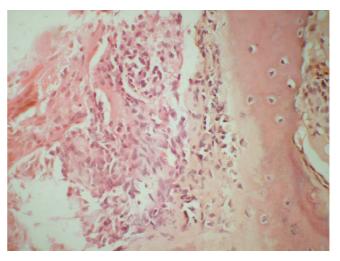

Figure 2
Higher magnification to show hyperchromatic cells with moderate nuclear pleomorphism H & E × 600.

another member of the unique family of tumors that may regress spontaneously [45].

Because some osteofibrous dysplasia-like tumors have progressed to classic adamantinomas, it is hypothesized that the former is a potential precursor of the latter, showing mesenchymal-to-epithelial transformation. There are two cases reported in the literature of progression from differentiated to the classic type [47]. There have been controversies as to the potential correlation among classic adamantinoma, osteofibrous dysplasia-like adamantinoma and osteofibrous dysplasia, all of which originate mainly in the tibial cortex and have close radiographic and histological similarities.

A probable histogenetic relationship exists between the three entities. Indeed, the only apparent difference between osteofibrous dysplasia and differentiated adamantinoma is the presence of an epithelial component readily identifiable on routine hematoxylin and eosin stained sections and their identification only by immunohistochemical means in about 80% of osteofibrous dysplasia lesions (Table 3).

Czerniak et al [45] proposed the existence of a continuum of fibro-osseous lesions with osteofibrous dysplasia at one end of the spectrum, classic adamantinoma at the other, and differentiated adamantinoma intermediately. This hypothesis is also supported by other authors [52,53]. Mirra [2] considered this possible relationship by calling osteofibrous dysplasia "juvenile adamantinoma". This concept, however does not rule out the possible existence of *de novo* osteofibrous dysplasia not related to adamantinoma. Sweet et al [54] studied 30 cases of osteofibrous

Table 3: Differences between Osteofibrous dysplasia and Adamantinoma

Features	Osteofibrous dysplasia	Adamantinoma				
Nature	Benign condition	Locally aggressive				
Age	Less than 10 years	2 year to 86 years				
Site	May involve both tibia and fibula.	90% tibial involvement, In 10–15% cases, ipsilateral fibular involvement, Rarely pretibial soft tissue and other bones				
Clinical presentation	 Pain, swelling, pseudoarthrosis, bowing, pathological fracture may occur 	 With or without Pain, swelling, pathological fracture in 25% cases 				
	 seldom progresses during childhood, and any progression of the lesion stops after puberty 	progressive during adult age				
Predisposing history of trauma	Absent	Present				
Radiology	Periosteal reaction present	Periosteal reaction is variable				
	Intra cortical	15% of cases, there is extracortical extension into soft tissues				
	Limited to anterior cortex	Single or multiple nodular lesions in one or more foci in medulla				
	Well marginated with marginal sclerosis, ground glass appearance	Sharply or poorly delineated osteolytic lesion. with septations and peripheral sclerosis, characteristic "soap- bubble" appearance				
Histopathology	Zonal phenomenon present	Absent				
1 3,	Scattered epithelial cells recognized on IHC	Presence of epithelial cells forming small nests/strands recognized in H&E				
Recurrence	Local recurrence in 25%.	Tends to recur in 18–32%				
Metastasis	No metastasis	Metastases may occur in 15–30%, Lung and Lymph nodes usually involved				
Regression	Spontaneous regression at puberty in 33% cases	Regression ± [45]				

dysplasia to determine whether it is a precursor lesion to adamantinoma. They concluded that there was no conclusive evidence of a precursor role for osteofibrous dysplasia. However cytogenetic studies have demonstrated similar alterations in the two lesions [55].

Relationship between adamantinoma and Ewing's sarcoma

Recently, the least common variant of adamatinoma has been described as Ewing's-like adamantinoma or adamantinoma-like Ewing's. The variant is characterized by anastomosing cords of small, uniform, round cells set in a myxoid stroma. These cells exhibit features of both epithelial cells and neuroendocrine cells on ultrastructural examination. Immunohistochemical studies have shown the tumor cells to contain both epithelial and neural antigens including the Ewing's sarcoma-related antigen [56,57]. Bridge et al [52] documented 11;22 translocation in the nuclei of cytokeratin-immunoreactive cells, and therefore considered the tumors to be variants of Ewing's sarcoma rather than Ewing-like adamantinoma. They termed the lesion "adamantinoma-like Ewing's sarcoma". In contrast, Hauben et al. reported that 12 cases of adamantinoma lacked both EWS-FLI-1 and EWS-ERG fusion transcripts [58]. Folpe et al. described three cases of "adamantinoma-like" Ewing's sarcoma showed a distinctly nested, epithelioid growth pattern with surrounding desmoplasia, and characteristically expressed high molecular-weight cytokeratins and pan-cytokeratins with genetic confirmation [59]. Recently Fujii et al reported a

case of adamantinoma-like Ewing's sarcoma with EWS-FLI1 fusion gene [60]. The histogenesis of this lesion is not clear; however, Ewing's sarcoma is considered to be derived from primitive, pluripotential stem cells that may differentiate into cells with mesenchymal, epithelial, and neuronal features. This may result in expression of phenotypes showing both epithelial and neuroectodermal differentiation in Ewing's sarcoma. These data indicate that tumors showing overlapping morphological and immunohistochemical features can be readily distinguished with molecular techniques. Appropriate treatment of this lesion has not yet been established, but standard pre- and postoperative chemotherapy and wide surgical excision for Ewing's sarcoma has been recommended. Recently, the risk-adapted treatment strategy including high dose chemotherapy (HDCT) with peripheral blood stem cells transplantation (PBSCT) has been proposed [61]. However, previous studies demonstrated that HDCT with PBSCT in the treatment of Ewing's sarcoma have limited benefits [62,63]. Further study will be needed to clarify the differences of prognosis and chemosensitivity between conventional Ewing's sarcoma and "adamantinoma-like Ewing's sarcoma".

Immunohistochemistry

Regardless of histologic subtypes, all adamantinomas have been uniformly positive for keratins 14 and 19 [21]. Immunohistochemically, the epithelial cells show coexpression of keratin, especially basal epithelial cell keratins (CKs 5, 14 and 19) and vimentin [64] (Fig 3). The keratin

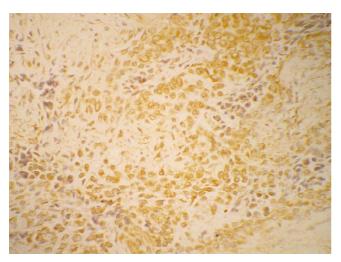

Figure 3 Immunohistochemistry for cytokeratin shows strong positivity with in the tumor cells × 600.

immunoreactivity pattern is independent of histologic subtype, despite marked variety in differentiation pattern, suggesting a common histogenesis for all subtypes of adamantinoma. Furthermore, the pattern is conserved both in local recurrences and in metastasis. The pattern differs significantly from other bone and soft tissue tumors with known epithelial characteristics, e.g., synovial sarcomas, chordomas, and epithelioid sarcomas, in that it lacks immunoreactivity of keratins 8 and 18. Therefore a basal epithelial cell-like differentiation of adamantinomas is suggested [21].

There is still debate as to whether the fibrous part should be designed as a benign neoplastic element of a biphasic tumour or as a reactive non-neoplastic tissue next to an epithelioid bone tumour. Bovee et al [65] examined the relationship between the epithelial and the stromal components of adamantinomas by comparing the immunohistochemical expression of the proliferation marker Ki-67, epidermal growth factor and epidermal growth factor receptor and fibroblast growth factor type 2 in the two cell populations. These antigenic factors were present either exclusively or predominantly in the epithelial component, suggesting that the epithelial component constitutes the primary proliferating neoplastic cell population that is able to stimulate a reactive fibrous growth. Additional studies by Hazelbag et al [66] utilizing DNA flow cytometry and p53 immunohistochemistry demonstrated aneuploidy and significant p53 immunoreactivity only in nuclei of cells of epithelial phenotype. Furthermore, in several cases with pulmonary metastasis, only cytokeratinpositive epithelial cells and not the osteofibrous stromal component were detected in the metastatic lesions. These results suggested that either adamantinoma consists of a malignant epithelial part with a reactive osteofibrous stroma or that the malignant epithelial cells develop next to a proliferating benign fibrous component.

Maki and Athanasou [67] correlated proto-oncogene product and matrix protein expression in osteofibrous dysplasia and adamantinoma. They found C-fos and c-jun, expression in OFD and in the fibrous and epithelial components of differentiated and classical adamantinomas. Staining for collagen IV, laminin and galectin-3, was seen in OFD and around cell nests in adamantinoma. However E-, P-, and N-cadherin expression was found only in classical adamantinoma. Osteonectin was detected in both the epithelial and fibrous components of adamantinomas, but osteopontin and osteocalcin were not seen in classical adamantinomas. The results show common expression of a number of oncoproteins and bone matrix proteins in adamantinoma and OFD.

Cytogenetics

Cytogenetic analysis has contributed greatly to the understanding of the histopathogenesis of adamantinoma and osteofibrous dysplasia. Unfortunately, because of their rarity, cytogenetic reports concerning these tumors are few. Review of previously reported cases reveal extra copies of chromosomes 7, 8, 12, 19, and/or 21 in classic and differentiated adamantinoma [55,68-70]. Extra copies of one or more of these same chromosomes with the exception of chromosome 19 have also been seen in osteofibrous dysplasia, lending further support to an osteofibrous dysplasia/adamantinoma relationship. Various studies related to cytogenetic analysis in adamantinoma are described in Table 4.

Cytopathology

There are several publications that confer the radiologic, clinical, and histopathologic features of adamantinoma; on the contrary, only few cases of the cytologic findings of adamantinoma are found [71-76]. Cytologic features of adamantinoma in various studies have been reviewed and described in Table 5.

Differential diagnosis

Because of its rarity and differing clinicoradiologic and histological patterns, adamantinoma may resemble numerous conditions (Table 6).

Behavior

Adamantinomas are locally aggressive tumor and are extremely slow growing with the potential to metastasize. Recurrence of tumor is frequent after inadequate therapy, and the behavior of the recurrent neoplasm resembles more and more that of a sarcoma. This low-grade, slowly-growing malignancy metastasizes in about 15–30 percent of cases by both hematogenous and lymphatic routes to

Table 4: Cytogenetic findings in Adamantinoma

Author	Type of adamantinoma	Karyotype
Mandahl et al [68]	Classic	46,XX,t(1;13;22), t(15;17)
Sozzi et al [69]	Classic	52,XY +7,+12,+13,+19,+der(7), +der(13)
Hazelbag et al [70]	Classic	50,XY,+7,+8,+12,+19
	Classic	50,XY,+7,+8, +12,+19
	Classic	51,XY,+X,+7,+12,+19,+21/50,
	Differentiated	48,XY,+7,+8
	Differentiated	46,XX,t(2;11), inv(11)
Kanamori et al [55]	Classic	54,XX,-1,+5,+der(7),+der(8), +der(9),+19,+20,+21,+mar1,+mar2
	Classic	7,8,12,19 extra copies
	Classic	7,8,12,19 extra copies
	Differentiated	54,XY,+5,+7,+8,+12,+12,+14,+19,+21/53

other parts of the body, usually to the lungs or nearby lymph nodes; bone and abdominal viscera make up a minority [25,27,65,77]. Although exhibiting varying histological patterns, no correlation between histology and clinical course was seen. However, Theros and Ishak [78] reported that the more malignant the lesion is, the less distinctive the honeycomb pattern. Some investigators think that the Ewing's sarcoma-like variant of conventional adamantinoma, is accompanied by more aggressive behavior and a poorer prognosis [56]. In addition intralesional treatment, male patient, pain at presentation, short duration of symptoms, young age (less than 20 years) and lack of squamous differentiation of tumor seem to influence an unfavorable clinical outcome [77].

Local recurrence rate varies from 18–32% [27,65]. Although ascertaining accurate mortality statistics is difficult because of the extremely rare nature of this tumor, mortality rates of 13% to 18% have been reported [25,27].

Treatment

Current treatment of adamantinoma, including en bloc tumor resection with wide operative margins with limb reconstruction and limb salvage, provides lower rates of local recurrence than has been previously reported [27]. Quereshi et al reported in a review of 70 patients, en bloc tumor resection with wide margins and limb salvage was shown to have 10 year survival rate of 87.2% [39]. Amputation for adamantinoma has not been shown to improve survival when compared with the limb preserving surgery but may be advisable if local recurrence occur or if en-bloc resection and limb salvage is not an option. The limb reconstruction can be performed with distraction osteogenesis, allografts, vascularised fibular autografts (preferred) and metallic segmental replacement [23]. Unfortunately neither radiation therapy nor chemotherapy has been proven effective in the treatment of this insidious tumor [28].

Conclusion

Although the incidence of adamantinoma is low, it is important to recognize this rare bone tumour, since in

Table 5: Cytopathology of Adamantinoma

Author	Age of patient	Site of tumor	Behavior of tumor	Cytologic features				
Hales and Ferrell [71]	NA	Tibia	Primary	Peripheral palisading, and prominent extracellular hyaline-like material				
Galera-Davidson, et al [72]	31	Tibia	Recurrent	Single-lying cells, small clusters and Indian files, with some nuclear molding. Three cell types (1) large polygonal cells with chromatin clearing, (2) smaller cells with poorly defined cytoplasm and dense chromatin and (3) fusiform cells				
Laucirica, et al [73]	25/M	Tibia	Primary	Numerous sheets and single cytologically bland spindle cells with "chromatinic membrane folds"				
Perez-Ordonez and Bedard [74]	Two cases	Lung	Metastatic	Small round and spindle cells with indistinct cytoplasm. The nuclei had delicate nuclear membranes, with finely dispersed chromatin and occasional micronucleoli. No pleomorphism.				
Tabei, et al [75]	One case	Lung	Metastatic	Clusters of small cells with either prominent nucleoli or spindle-shaped hyperchromatic nuclei.				
Flowers et al [76]	One case, 32/ M	Tibia, Lung	Recurrent and metastatic	Numerous nuclear membrane grooves within the polygonal cells				

NA: Not available

Table 6: Differential diagnosis of Adamantinoma

			mantinoma								
Lesions	Age (yrs)	Sex M:F	Site	Location	Clinical Features	Radiological Features	Gross	Microscopy	IHC	Treatment	Remarks
Aneurrysmal bone cyst	10–15	1:1	Vertebrae, flat bones, humerus, tibia	Metaphysis	Usually history of trauma, f/b gradually increasing swelling with little pain. There may be pathological fracture or spinal pressure symptoms	Well defined radiolucent, eccentric cyst	Spongy hemorrhagic mass	Fibrous tissue, vascular spaces	IGF-I	Curettage with bone grafting	May heal spontaneously Benign
Unicamaral bone cyst	10–20	3:1	Humerus, femur	Metaphysis	Usually asymptomatic	Well demarcated, radiolucent cyst extending up to physeal plate	Cystic mass	Well vascularised fibrous tissue with hemosiderin and cholesterol clefts	NA	Curettage with bone grafting	Benign
Fibrous dysplasia	10–30	3:2	Neck of femur, tibia, base of skull	Metaphysis diaphysis	May be mono or polyostotic, pathological fractures and progressive deformity	Cystic areas in metaphysis, lucent patches typically have ground glass appearance	Coarse gritty, Grayish yellow	Loose cellular fibrous tissue with widespread patches of woven bone and scattered giant cells	NA	Depending upon location and type of deformity	Locally aggressive, rarely sarcoma Develops, Associated Albright syndrome
Chondromyxoid Fibroma	10–25	1:1	Tibia, fibula, femur, feet, pelvis	Metaphysis	Asymptomatic, pathological fracture	Eccentrically placed lytic lesion with well defined sclerotic margins	Solid yellowish white or tan	Patches of myxomatous tissue with stellate cells, islands of hyaline cartilage, fibrous tissue	S-100	Excision	Benign
Giant cell tumor	20–40	4:5	Epiphysis and metaphysis	Femur, tibia, radius	Pain with swelling, pathological fracture	Eccentric, cystic lesion in mature bone, extending up to the subchondral plate, soap bubble appearance	Reddish fleshy mass	Multinucleated giant cells, stromal cells, cellular atypia with mitotic figures	Muscle actin, alpha-smooth muscle actin and CD68	Depending upon severity of lesion, curettage with bone graft to excision	Potentially malignant, 50% recur, 10% metastasize
Eosinophilic granuloma	5–10	2:1	Metaphysis	Flat bones, mandible, spine and long bones	Local pain, swelling and tenderness	Well demarcated oval radiolucent area, associated with marked reactive sclerosis	Soft, granular or gelatinous mass	Sheets of Langerhan's cells	CD-1a, S-100	Excision or curettage	Usually heals spontaneously
Osteomyelitis	Any age	Male outnumbe rs female	Metaphysis, diaphysis	Distal femur, proximal tibia, proximal femur and proximal humerus	Discharging sinus, fever, malaise, local pain and swelling	Multiple aggressive lytic lesions, serpiginous lytic pattern is more specific sequestrum and involucrum are often seen	Bone destruction, cavities containing pus with sequestrum	Inflammatory cells around areas of acellular bone or microscopic sequestra, prominent periosteal bone proliferation	NA	Removal of sequestrum antibiotic, excision of sinuses	Variable prognosis
Chondrosarcoma	30–60	3:1	Metaphysis	Pelvis, rib, humerus, femur, vertebrae	Dull ache or gradullay enlarging lump	Radiolucent area with central flecks of calcification	Lobulated with gelatinous shiny areas	Lobules of highly atypical cells, including binucleate cells.	S-100, Vimentin	Wide excision	Malignant
Epithelial metastasis	Any age	Variable	Pattern of these lesions is more diffuse than regional	Vertebrae, pelvis, rib, femur, skull, humerus(rare below elbow and knees)	Pain	Bone destruction, osteolytic; osteoblastic response with Ca prostate	Osteolytic, rarely sclerotic	Malignant cells with vascular invasion	Depend on the site of primary	Osteoclast inhibiting agents, radiation therapy	Most common primaries breast, prostate, lung, kidney, and thyroid

http://www.diagnosticpathology.org/content/3/1/8

Table 6: Differential diagnosis of Adamantinoma (Continued)

	nangioendo ioma	20–30	2:1	Metaphyseal, diaphyseal, or, less commonly, epiphyseal.	Calvarium, femur, tibia and feet	Pain and swelling	Expansive, osteolytic and poorly demarcated lesions. "soap- bubble" matrix with a sclerotic margin	Well- circumscribed, irregular borders soft, bright red hemorrhagic appearance	Solid nests and anastomosing cords of round, polygonal, or spindle-shaped cells with eosinophilic cytoplasm. Intracytoplasmic vacuolization	Factor VIII, CD31, CD34	Depending on the grade of the lesion currettage, or wide resection	Multifocal in up to 50% of cases and may be mono-ostotic or polyostotic locally aggressive, metastasize to bone and lung
Angi	osarcoma	Any age	Older male	Metaphyseal and diaphyseal	Any bone, multifocal	Pain and swelling	Eccentric, lytic, metaphyseal and diaphyseal, well circumscribed areas of rarefaction	Variable	Anastomosing vascular channels lined by highly atypical endothelial cells	Factor VIII, CD31, CD34	Wide resection and adjuvant therapy	Malignant
None fibro	ossifying mas	10–20	1:1	Tibia, femur	Metaphysis	Pain	Eccentric, sharply delimited lesion	Solid, Granular, brown, dark red	Fibrous tissue arranged in storiform pattern, foamy and hemosiderin laden macrophages	Little or no application	Not necessary	Benign

ABBREVIATION: IGF: Insulin like growth factor, IHC: Immunohistochemistry, f/b: followed by, NA: Not applicable

early stages of the disease adequate treatment will result in an excellent prognosis. The histologic features of primary adamantinoma are usually characteristic enough for a presumptive diagnosis; however, the rarity and the heterogeneity of the tumor could pose diagnostic uncertainty in some cases, especially those arising in non-tibial locations. Extensive sampling of the lesion is important, especially in the differentiated adamantinoma where the epithelial component may be seen only focally. To assure the histological diagnosis pathologists should employ immunohistochemistry for demonstrating the sometimes sparse epithelial cell nests when radiology is suggestive for adamantinoma. Correct diagnosis should lead to resection with wide surgical margins.

Competing interests

The author(s) declare that they have no competing interests.

Authors' contributions

DJ and VKJ are primarily responsible for drafting, literature search, and submission of the manuscript. RKV established the diagnosis of the case described in figures. PR and YK provided images. All authors have read and approved the final manuscript.

References

- Van Rijn R, Bras J, Schaap G, Van den Berg H, Maas M: Adamantinoma in childhood: report of six cases and review of the literature. Pediatr Radiol 2006, 36:1068-74.
- Mirra JM: Adamantinoma and fibrous dysplasia. In Bone tumors 1st edition. Edited by: Mirra JM. Lea & Febiger, Philadelphia; 1989:1203-1231.
- 3. Maier C: Ein primäres myelogenes Plattenepithelcarcinom der Ulna. Bruns' Beitr Klin Chir 1900, 26:533.
- Fisher B: Primary adamantinoma of the tibia. Z Pathol 1913, 12:422-441.
- Schulenburg CA: Adamantinoma. Ann R Coll Surg Engl 1951, 8:329-353
- Ryrie BJ: Adamantinoma of the tibia: aetiology and pathogenesis. BMJ 1932, 2:1000-1003.
- Dockerty MB, Meyerding HW: Adamantinoma of the tibia. Report of 2 new cases. JAMA 1942, 119:932-937.
- Baker PL, Dockerty MB, Coventry MB: Adamantinoma (socalled) of the long bones. | Bone | Joint Surg Am 1954, 36-A:704-20.
- Lederer H, Sinclair AJ: Malignant synovioma simulating "adamantinoma of the tibia". J Pathol Bacteriol 1954, 67:163-169.
- Naji AF, Murphy JA, Stasney RJ, Neville WE, Chrenka P: So-called adamantinoma of long bones. J Bone Joint Surg 1964, 46:151-158.
- Changus GW, Speed JS, Stewart FW: Malignant angioblastoma of bone. Cancer 1957, 10:540-49.
- 12. Elliot GB: Malignant angioblastoma of long bone. So-called "tibial adamantinoma". J Bone Joint Surg 1962, 44-B:25-33.
- Llombart-Bosch A, Ortuno-Pacheco G: Ultrastructural findings supporting the angioblastic nature of the so-called adamantinoma of the tibia. Histopathology 1978, 2:189-200.
- Reed RJ: Malignant myxoid angioblastoma of bone. Am J Surg Pathol 1982, 6:159-63.
- Vinogradova TPO: sosudistom genez tak nazyvaemykh adamantinom (pervichnykh epitelial'nykh opukholei) dlin-nykh trubchatykh kostei. Arkh Patol 1969, 31:14-24.
- 16. Lichtenstein L: Bone tumors. 5th edition. Louis: Mosby; 1977:355.
- Jaffe HL: Tumors and Tumorous Conditions of the Bones and Joints. Philadelphia. Lea and Febiger 1958.

- Saacebra JA, Gutierrez DD, Dimas MD: Adamantinoma de la tibia. Observationes ultrastructurales. Revista m# {233}dicadel Hospital general, Mexico. 1968, 31:241-252.
- Rosai J, Pincus GS: Immunohistochemical demonstration of epithelial differentiation in adamantinoma of the tibia. Am J Surg Pathol 1982, 6:427-434.
- Ishida T, Iijima T, Kikuchi F, Kitagawa T, Tanida T, Imamura T, Machinami R: A clinicopathological and immunohistochemical study of osteofibrous dysplasia, differentiated adamantinoma, and adamantinoma of long bones. Skeletal Radiol 1992, 21:493-502.
- 21. Hazelbag HM, Fleuren GJ, van den Broek LJCM, Taminiau AHM, Hogendoorn PCW: Adamantinoma of the long bones: Keratin subclass immunoreactivity pattern with reference to its histogenesis. Am J Surg Pathol 1993, 17:1225-33.
- Jundt G, Remberger K, Roessner A, Schulz A, Bohndorf K: Adamantinoma of long bones. A histopathological and immunohistochemical study of 23 cases. Pathol Res Pract 1995, 191:112-20.
- Khan MH, Darji R, Rao U, McGough R: Leg pain and swelling in a 22-year-old man. Clin Orthop Relat Res 2006, 448:259-66.
- Springfield DS, Rosenberg AE, Mankin HJ, Mindell ER: Relationship between osteofibrous dysplasia and adamantinoma. Clin Orthop 1994, 309:234-244.
- Moon NF, Mori H: Adamantinoma of the appendicular skeleton – updated. Clin Orthop 1986, 204:215.
- Kumar D, Mulligan ME, Levine AM, Dorfman HD: Classic adamantinoma in a 3-year-old. Skeletal Radiol 1998, 27:406-9.
- Keeney GL, Unni KK, Beabout JW, Pritchard DJ: Adamantinoma of long bones. A clinicopathologic study of 85 cases. Cancer 1989, 64:730
- Ulmar B, Delling G, Werner M, Huch K, Reichel H: Classical and atypical location of adamantinomas – presentation of two cases. Onkologie 2006, 29:276-8.
- Huvos AG, Marcove RC: Adamantinoma of long bones. A clinicopathological study of fourteen cases with vascular origin suggested. J Bone Joint Surg Am 1975, 57:148-54.
- 30. Sherman GM, Damron TA, Yang Y: CD99 positive adamantinoma of the ulna with ipsilateral discrete osteofibrous dysplasia. Clin Orthon Relat Res 2003. 408:256-61
- plasia. Clin Orthop Relat Res 2003, 408:256-61.
 31. Makhson AN, Bulycheva IV, Kuz'min IV, Pavlenko TV: Adamantinoma of long tubal bones. Arkh Patol 2006, 68:14-8.
- Bourne MH, Wood MB, Shives TC: Adamantinoma of the radius: a case report. Orthopedics 1988, 11:1565-1566.
- Lasda NA, Hughes EC Jr: Adamantinoma of the ischium. Case report. J Bone Joint Surg Am 1979, 61:599-600.
- Beppu H, Yamaguchi H, Yoshimura N, Atarashi K, Tsukimoto K, Nagashima Y: Adamantinoma of the rib metastasizing to the liver. Intern Med 1994, 33:441-445.
- 35. Dini LI, Mendonca R, Adamy CA, Saraiva GA: Adamantinoma of the spine: case report. Neurosurgery 2006, 59:E426.
- Diepeveen WP, Hjort GH, Pock-steen OC: Adamantinoma of the capitate bone. Acta radiol 1960, 53:377-84.
- Bambirra EA, Nogueira AM, Miranda D: Adamantinoma of the soft tissue of the leg. Arch Pathol Lab Med 1983, 107:500-1.
- Mills SE, Rosai J: Adamantinoma of the pretibial soft tissue. Clinicopathologic features, differential diagnosis, and possible relationship to intraosseous disease. Am J Clin Pathol 1985, 83:108-14.
- Qureshi AA, Shott S, Mallin BA, Gitelis S: Current trends in the management of adamantinoma of long bones. An international study. J Bone Joint Surg Am 2000, 82:1122-31.
- Altmannsberger M, Poppe H, Schauer A: An unusual case of adamantinoma of long bones. J Cancer Res Clin Oncol 1982, 104:315-20.
- Van Schoor JX, Vallaeys JH, Joos GF, Roels HJ, Pauwels RA, Van Der Straeten ME: Adamantinoma of the tibia with pulmonary metastases and hypercalcemia. Chest 1991, 100:279-81.
- Levine SM, Lambiase RE, Petchprapa CN: Cortical lesions of the tibia: characteristic appearances at conventional radiography. Radiographics 2003, 23:157-77.
 Van der Woude HJ, Hazelbag HM, Bloem JL, Taminiau AH, Hogen-
- Van der Woude HJ, Hazelbag HM, Bloem JL, Taminiau AH, Hogendoorn PC: MRI of adamantinoma of long bones in correlation with histopathology. Am J Roentgenol 2004, 183(6):1737-44.
- Unni KK: Dahlin's Bone Tumors: General Aspects and Data on 11,087 Cases. 5th edition. Philadelphia, Pa: Lippincott-Raven; 1996:333-342.

- Czerniak B, Rojas-Corona R, Dorfman H: Morphologic Diversity of Long Bone Adamantinoma. The Concept of Differentiated (Regressing) adamantinoma and its Relationship to Osteofibrous Dysplasia. Cancer 1989, 64:2319-2334.
- Unni KK, Dahlin DC, Beabout JW, Ivins JC: Adamantinomas of long bones. Cancer 1974, 34:1796-1805.
- 47. Hazelbag HM, Taminiau AHM, Fleuren GJ, Hogendoorn PCW: Adamantinoma of the long bones. A clinicopathological study of thirty-two patients with emphasis on histologic subtype, precursor lesion, and biological behavior. J Bone Joint Surg Am 1994, 76:1482-1499.
- Donner R, Dikland R: Adamantinoma of the tibia. A long-standing case with unusual histological features. J Bone Joint Surg Br 1966, 48:138-44.
- Weiss SW, Dorfman HD: Adamantinoma of long bone. An analysis of nine new cases with emphasis on metastasizing lesions and fibrous dysplasia-like changes. Hum Pathol 1977, 8:141-53.
- Hazelbag HM, Laforga JB, Roels HJ, Hogendoorn PC: Dedifferentiated adamantinoma with revertant mesenchymal phenotype. Am J Surg Pathol 2003, 27:1530-7.
- Povysil C, Kohout A, Urban K, Horak M: Differentiated adamantinoma of the fibula: a rhabdoid variant. Skeletal Radiol 2004, 33:488-92.
- Bridge JA, Dembinski A, DeBoer J, Travis J, Neff JR: Clonal chromosomal abnormalities in osteofibrous dysplasia. Cancer 1994, 73:1746-1752.
- Ueda Y, Blasius S, Edel G, Wuisman P, Bocker W, Roessner A: Osteofibrous dysplasia of long bones – A reactive process to adamantinomatous tissue. J Cancer Res Clin Oncol 1992, 118:152-156.
- 54. Sweet DE, Vinh TN, Devaney K: Cortical osteofibrous dysplasia of long bone and its relationship to adamantinoma. A clinicopathologic study of 30 cases. Am | Surg Pathol 1992, 16:282-90.
- 55. Kanamori M, Antonescu CR, Scott M, Bridge RS Jr, Neff JR, Spanier SS, Scarborough MT, Vergara G, Rosenthal HG, Bridge JA: Extra copies of chromosomes 7, 8, 12, 19, and 21 are recurrent in adamantinoma. J Mol Diagn 2001, 3:16-21.
- Lipper S, Kahn LB: Case report 235. Ewing-like adamantinoma of the left radial head and neck. Skeletal Radiol 1983, 10:61-6.
- Meister P, Konrad E, Hübner G: Malignant tumor of humerus with features of "adamantinoma" and Ewing's sarcoma. Pathol Res Pract 1979, 166:112-22.
- 58. Hauben E, van den Broek LCJM, van Marck E, Hogendoom PCW:
 Adamantinoma-like Ewing's sarcoma and Ewing's-like adamantinoma. The t(11;22), t(21;22) status. J Pathol 2001, 195:218-221.
- Folpe AL, Goldblum JR, Rubin BP, Shehata BM, Liu W, Dei Tos AP, Weiss SW: Morphologic and immunophenotypic diversity in Ewing family tumors. A study of 66 genetically confirmed cases. Am J Surg Pathol 2005, 29:1025-1033.
- Fujii H, Honoki K, Enomoto Y, Kasai T, Kido A, Amano I, Kumamoto M, Morishita T, Mii Y, Nonomura A, Takakura Y: Adamantinomalike Ewing's sarcoma with EWS-FLII fusion gene: a case report. Virchows Arch 2006, 449:579-84.
- Rodriguez-Galindo C, Spunt SL, Pappao AS: Treatment of Ewing Sarcoma family of tumors: current status and outlook for the future. Med Pediatr Oncol 2003, 40:276-287.
- Burdach S, Jurgens H, Peters C, Nurnberger W, Mauz-Korholz C, Korholz D, Paulussen M, Pape H, Dilloo D, Koscielniak E, et al.: Myeloablative radiochemotherapy and hematopoietic stem-cell rescue in poor-prognosis Ewing's sarcoma. J Clin Oncol 1993, 11:1482-1488.
- 63. Burdach S, Meyer-Bahlburg A, Laws HJ, Haase R, van Kaik B, Metzner B, Wawer A, Finke R, G¶bel U, Haerting J, Pape H, Gadner H, Dunst J, Juergens H: High-dose therapy for patients with primary multifocal and early relapsed Ewing's tumors: results of two consecutive regimens assessing the role of total-body irradiation. J Clin Oncol 2003, 21:3072-3078.
- 64. Maki M, Saitoh K, Kaneko Y, Fukayama M, Morohoshi T: Expression of cytokeratin 1, 5, 14, 19 and transforming growth factors-beta I, beta2, beta3 in osteofibrous dysplasia and adamantinoma: A possible association of transforming growth factor-beta with basal cell phenotype promotion. Pathol Int 2000, 50:801-7.
- Bovee JV, van den Broek LJ, de Boer WI, Hogendoorn PC: Expression of growth factors and their receptors in adamantinoma

- of long bones and the implication for its histogenesis. J Pathol 1998. 184:24-30.
- Hazelbag HM, Fleuren GJ, Cornelisse CJ, van den Broek LJ, Taminiau AH, Hogendoorn PC: DNA aberrations in the epithelial cell component of adamantinoma of long bones. Am J Pathol 1995, 147:1770-9.
- 67. Maki M, Athanasou N: Osteofibrous dysplasia and adamantinoma: correlation of proto-oncogene product and matrix protein expression. Hum Pathol 2004, 35:69-74.
- 68. Mandahl N, Heim S, Rydholm A, Willen H, Mitelman F: **Structural chromosome aberrations in an adamantinoma.** *Cancer Genet Cytogenet* 1989, **42**:187-190.
- Sozzi G, Miozzo M, Palma SD, Minelli A, Calderone C, Danesino C, Pastorino U, Pierotti MA, Porta GD: Involvement of the region 13q14 in a patient with adamantinoma of the long bones. Hum Genet 1990, 85:513-515.
- 70. Hazelbag HM, Wessels JW, Mollevangers P, Van den Berg E, Molenaar WM, Hogendoorn PCW: Cytogenetic analysis of adamantinoma of long bones: further indications for a common histogenesis with osteofibrous dysplasia. Cancer Genet Cytogenet 1997, 97:5-11.
- 71. Hales MS, Ferrell LD: Fine-needle aspiration biopsy of tibial adamantinoma: A case report. Diagn Cytopathol 1988, 4:67-70.
- Galera-Davidson H, Fernandez-Rodriguez A, Torres-Olivera FJ, Gomez-Pascual A, Moreno-Fernandez A: Cytologic diagnosis of a case of recurrent adamantinoma. Acta Cytol 1989, 33:635-638.
- 73. Laucirica R, Mody D, MacLeay L, Kearns RJ, Ramzy I: Adamantinoma: A case report with aspiration cytology and differential diagnostic and immunohistochemical considerations. *Acta Cytol* 1992, 36:951-956.
- Perez-Ordonez B, Bedard YC: Metastatic adamantinoma diagnosed by fine-needle aspiration biopsy of the lung. Diagn Cytopathol 1994, 10:347-351.
- Tabei S, Abdollahi B, Nili F: Diagnosis of Metastatic Adamantinoma of the Tibia by Pulmonary Brushing Cytology. Acta Cytol 1988, 32:579-581.
- Flowers R, Baliga M, Guo M, Liu SS: Tibial adamantinoma with local recurrence and pulmonary metastasis: report of a case with histocytologic findings. Acta Cytol 2006, 50:567-73.
- Fletcher CDM, Unni KK, Mertens F: WHO: Classification of Tumors – Pathology and genetics of tumors of soft tissue and bone. I.A.R.C. Press: Lyon; 2002:332-4.
- Theros EG, Ishak BW: An exercise in radiologic-pathologic correlation. Radiology 1967, 89:747-752.

Publish with **Bio Med Central** and every scientist can read your work free of charge

"BioMed Central will be the most significant development for disseminating the results of biomedical research in our lifetime."

Sir Paul Nurse, Cancer Research UK

Your research papers will be:

- available free of charge to the entire biomedical community
- peer reviewed and published immediately upon acceptance
- cited in PubMed and archived on PubMed Central
- yours you keep the copyright

Submit your manuscript here: http://www.biomedcentral.com/info/publishing_adv.asp

