RETRACTION NOTE

Open Access

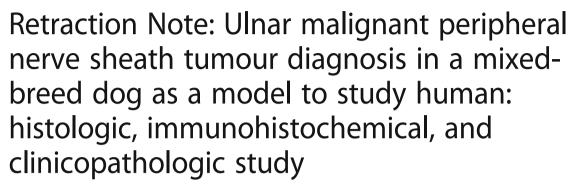



Abbas Tavasoly¹, Javad Javanbakht^{1*}, Fariba Khaki¹, Ehsan Hosseini², Alimohammad Bahrami², Mehdi Aghamohammad Hassan³ and Mohammadmehdi Mirabad³

The Editor-in-Chief and Publisher have retracted this article [1] because the scientific integrity of the content cannot be guaranteed. An investigation by the Publisher found it to be one of a group of articles we have identified as showing evidence suggestive of attempts to subvert the peer review and publication system to inappropriately obtain or allocate authorship. This article showed evidence of plagiarism (most notably from the articles cited [2–6]) and peer review and authorship manipulation.

Author details

¹Department of Pathology, Faculty of Veterinary Medicines, Tehran University, Tehran, Iran. ²Paraveterinary Faculty of Ilam, University of Ilam, Ilam, Iran. ³Department of Clinical Science, Faculty of Veterinary Medicine, Tehran University, Tehran, Iran.

Received: 17 October 2016 Accepted: 19 October 2016 Published online: 02 November 2016

References

- Tavasoly A, Javanbakht J, Khaki F, Hosseini E, Barhami A, Hassan MA, Mirabad M. Ulnar malignant peripheral nerve sheath tumour diagnosis in a mixed-breed dog as a model to study human: histologic, immunohistochemical, and clinicopathologic study. Diagn Pathol. 2013;8:86.
- Pavarini P, Gomes DC, Bandinelli MB, Wouters F, Sonne L, Driemeier D, Farias da Cruz CE. Malignant peripheral nerve sheath tumor as a cause of chronic cardiac insufficiency in cattle. Acta Vet Scand. 2013;55:7.
- Chijiwa K, Uchida K, Tateyama S. Immunohistochemical evaluation of canine peripheral nerve sheath tumors and other soft tissue sarcomas. Vet Pathol. 2004;41(4):307–18.
- Park J-W, Woo G-H, Jee H, Jung D-W, Youn H-Y, Choi M-C, Kim D-Y. Malignant peripheral nerve sheath tumour in the liver of a dog. J Comp Pathol. 2011:144(2–3):223–6.
- Fattahian H, Mortazavi P, Moosavian H, Mohyeddin H, Moridpour R. Immunohistochemical study of a canine neurofibroma. J S Afr Vet Assoc. 2012;83(1):18.

¹Department of Pathology, Faculty of Veterinary Medicines, Tehran University, Tehran, Iran



 Schulman FY, Johnson TO, Facemire PR, Fanburg-Smith JC. Feline peripheral nerve sheath tumors: histologic, immunohistochemical and clinicopathologic correlation (59 tumors in 53 cats). Vet Pathol. 2009;46(6):1166–80.

© The Author(s). 2016 **Open Access** This article is distributed under the terms of the Creative Commons Attribution 4.0 International License (http://creativecommons.org/licenses/by/4.0/), which permits unrestricted use, distribution, and reproduction in any medium, provided you give appropriate credit to the original author(s) and the source, provide a link to the Creative Commons license, and indicate if changes were made. The Creative Commons Public Domain Dedication waiver (http://creativecommons.org/publicdomain/zero/1.0/) applies to the data made available in this article, unless otherwise stated.

^{*} Correspondence: javadjavanbakht@ut.ac.ir