Proceedings

Open Access

Quantitative analytical technique applied to histopathology of birds infected experimentally by the virus of chicken anemia virus Luz García^{*1}, Victor Bermudez², Mariela Brett¹, Luzmila Peroza¹, Juan Landa¹ and Franklin Borregales¹

Address: ¹Anatomic Pathology Lab, National Institute of Agricultural Research (INIA), AR, Venezuela and ²Department of Pathology, Central University of Venezuela. School of Veterinary Medicine. AP-4563, AR, Venezuela

Email: Luz García* - lmgarcia@yahoo.es * Corresponding author

from 9th European Congress on Telepathology and 3rd International Congress on Virtual Microscopy Toledo, Spain. 15–17 May 2008

Published: 15 July 2008

Diagnostic Pathology 2008, 3(Suppl 1):S21 doi:10.1186/1746-1596-3-S1-S21

This article is available from: http://www.diagnosticpathology.org/content/3/S1/S21

© 2008 García et al; licensee BioMed Central Ltd.

This is an open access article distributed under the terms of the Creative Commons Attribution License (<u>http://creativecommons.org/licenses/by/2.0</u>), which permits unrestricted use, distribution, and reproduction in any medium, provided the original work is properly cited.

Abstract

This research was conducted on ten glass slides selected from the histopathology evaluation chickens. Five slides of control's chickens healthy and five slides of chickens infected experimentally with chicken anemia virus (CAV slide) between one and twenty-one days post infection (PI), they were analyzed in magnifications of 200× and 400×. Histopathology showed severe bone marrow hypoplasia to complete aplasia, fully depletion of the erythrocytic and granulocytic series, both accompanied by space occupying adipocytic replacement. Foci of erythropoietic hyperplasia with intense mielopoietic activity, some hemocytoblast increased of size, with large nucleus. A quantitative analytical technique by Positive Pixel Count Algorithm was applied. It demonstrated that measures area stained of control slides were higher than CAV slides (Average: 61% vs. 25%, respectively). So, the control slides showed strong positivity, due to the presence of bigger quantity of cells of erythrocytic and granulocytic series. The CAV slides of seven days PI had high positivity (average: 94%), it was explained because the chicken anemia virus takes place severe lesions between ten to seventeen days PI, after 21 days PI the cellular regeneration is observed that is evidenced by means of focuses of erythroblastoid cells hyperplasia. This technique demonstrates in a quantitative way the severe decrease of the cellular components of the bone marrow in presence of the infection for CAV, supporting with numeric data the histology image evaluated by the pathologist. Therefore, it can be used as support to the histopathology of field samples to evaluate the presence of lesions taken place by CAV and this way to improve the quality and efficiency of the veterinary pathology services.

Introduction

Chicken anemia virus (CAV) is a small, non-enveloped, single-stranded DNA virus, first isolated by Yuasa et al.

(1979), a Gyrovirus, within the family Circoviridae [1]. The virus causes aplastic anaemia, generalized lymphoid atrophy and increased mortality after infection of day-old

susceptible chickens [2]. The virus causes severe depletion of cortical thymocytes and erythroblastoid cells in the bone marrow, leading to immunodeficiency and anemia [3], because the VAIA lacks the necessary enzymes to reproduce its DNA in an independent way, it requires the cells to be divided very quickly [4]. The Positive Pixel Count is a multipurpose algorithm that measures area and intensity of staining for two-colored slides. This technique is useful as support to improve the histopathology evaluation making it objective by means of quantitative analytical techniques and this way, to improve the quality and efficiency of the pathology services. The purpose of this study was to apply quantitative analytical technique to histopathology of birds infected experimentally by the virus of chicken anemia virus.

Materials and methods Samples

10 glass slides stained with H&E, selected of the histopathology evaluations of chickens. Five slides coming from chickens healthy controls and five slides coming from chickens infected experimentally with chicken anemia virus (CAV slide) between one and twenty one days PI, they were analyzed in m agnifications of 200× and 400×.

Positive Pixel Count Algorithm (Aperio®)

Positive Pixel Count is a multipurpose algorithm that measures area and intensity of staining for two-colored slides. Pixels are classified according to colour and intensity of staining. Pixel counts (area) are calculated for strong positive (Red), positive (Orange), weak positive (Yellow), and negative (Blue) pixels. This is useful for measuring positivity as a fraction of total stained area.

Results

Histopathology showed bone marrow with abundant cells of the erythrocytic and granulocytic series from chickens healthy controls (Figure 1) and severe bone marrow hypoplasia and/or complete aplasia, fully depletion of the erythrocytic and granulocytic series, both accompanied by space occupying adipocytic replacement (Figure 2) in the birds of 10, 14, 17 and 21 days after inoculation. A quantitative analytical technique by Positive Pixel Count Algorithm was applied. The data are shown below in Table 1.

Discussion

The results demonstrated that the number of Strong Positive and Positivity (%) of control slides were higher than CAV slides (Average: 61% vs. 25%, respectively). The control slides showed strong positivity, due to the presence of bigger quantity of erythroblastoid cells. The CAV slides of 7 days PI had high positivity (average: 94%), because the CAV produces the lesions but severe starting from the 10 days PI up 21 days PI, after the cellular regeneration is

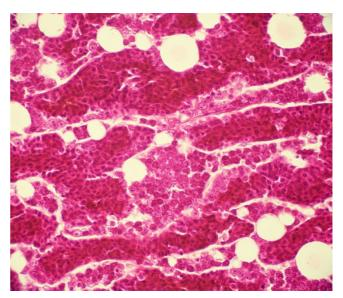

Figure I Bone marrow of control bird 10 days age (400×, H&E).

observed, being able to be evidenced by means of focuses of erythroblastoid cells hyperplasia.

Conclusion

This technique demonstrated in a quantitative way the severe decrease of the cellular components of the bone marrow in presence of the infection for CAV, supporting with numeric data the histology image evaluated by the

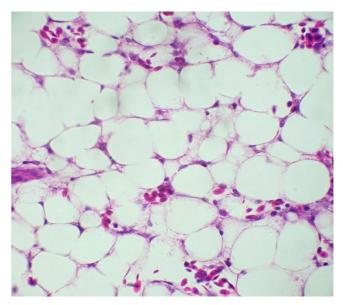

Figure 2 Bone marrow of bird infected with CAV 10 days PI (400×, H&E).

| DAYS PI | Magnification × | CONTROL | | CAV | |
|---------|-----------------|---------------------------|----------------|---------------------------|----------------|
| | | Number of Strong Positive | Positivity (%) | Number of Strong Positive | Positivity (%) |
| 7 | 200 | 343704 | 86% | 20215 | 91% |
| | 400 | 507440 | 96% | 184450 | 97% |
| 10 | 200 | 380520 | 54% | 4112 | 18% |
| | 400 | 317731 | 100% | 675 | 11% |
| 14 | 200 | 264432 | 41% | 2505 | 5% |
| | 400 | 506791 | 28% | 5156 | 9% |
| 17 | 200 | 138707 | 40% | 46 | 4% |
| | 400 | 147699 | 89% | 6262 | 2% |
| 21 | 200 | 274310 | 29% | 13926 | 10% |
| | 400 | 589143 | 43% | 217787 | 8% |
| Average | | 320148,22 | 61% | 26371,88 | 25% |

Table I: Number of Strong Positive and Positivity (%) of Control slides and CAV slides in magnification 200× and 400×.

pathologist. Therefore, it can be used as support to the histopathology of field samples to evaluate the presence of lesions taken place by CAV in the farms and this way to improve the quality and efficiency of the veterinary pathology services.

Acknowledgements

This article has been published as part of *Diagnostic Pathology* Volume 3 Supplement 1, 2008: New trends in digital pathology: Proceedings of the 9th European Congress on Telepathology and 3rd International Congress on Virtual Microscopy. The full contents of the supplement are available online at <u>http://www.diagnosticpathology.org/supplements/3/S1</u>

References

- 1. Pringle CR: Virus taxonomy at the XIth International Congress of Virology. Arch. Virol 1999, 144:2065-2069.
- 2. Engstrom BE, Luthman M: Blue wing disease of chickens: experimental infection with a Swedish isolate of chicken anaemia agent and an avian reovirus. Avian Pathol 1984, 13:23-32.
- Noteborn MHM, Koch G: Chicken anaemia virus infection: molecular basis of pathogenicity. Avian Pathol 1995, 24:11-31.
- Schat K: Traducción: Dr. Néstor A. Mossos. Instituto Colombiano Agropecuario – ICA. El virus de La Anemia Infecciosa Aviar (VAIA): un patógeno inmunosupresor de gran importancia. Departamento de Microbiología e Inmunología. Escuela de Medicina Veterinaria Universidad de Cornell Ithaca, NY 14853, USA; 2005.
- Yuasa N, Tanigushi T, Yoshida I: Isolation and some characteristics of and agent inducing anemia in chicks. Avian Dis 1979, 23:366-385.

