CASE REPORT Open Access



Pulmonary papillary adenoma with malignant potential: a case report and literature review

Ping Liu¹, Junjian Feng^{2*}, Min Yang³, Jinggiu Chen¹, Luyao Fu¹ and Junxu Lu¹

Abstract

Background Pulmonary papillary adenoma is a rare benign tumor in the periphery of the lung. We report a 66-year-old female patient with a tumor in the lower lobe of the right lung and present the clinicopathological features and review the literature

Case presentation A tumor in the lower lobe of the right lung was found incidentally on chest X-ray during the physical examination of the patient, and the patient occasionally had a dry cough that was not treated. The tumor was clearly demarcated and lobulated on CT scan. After 2 years of follow-up, the boundary of the tumor was still clear, with more lobulations and the enhanced scan showed uniform enhancement. Grossly, the tumor had a granular cut surface and was easy to fall off, which was helpful for the diagnosis of papillary adenoma during intraoperative frozen examination. Under the microscope, most areas of the tumor had the typical morphological structure of papillary adenoma. However, the tumor locally protruded into the surrounding lung tissue, accompanied by crowded cells and high cell proliferation index. It was suggested that this case of papillary adenoma had malignant potential and needed active intervention and treatment.

Conclusion Pulmonary papillary adenoma is a rare epithelial tumor with malignant potential. Surgical treatment should be performed as soon as possible after diagnosis to prevent malignant transformation.

Keywords Pulmonary papillary adenoma, Peripheral tumor, Alveolar adenoma, Lung tumor, Malignant potential

Background

Pulmonary papillary adenoma is a rare benign epithelial tumor of the lung, which often occurs in the periphery of the lung. Spencer et al. [1] first reported it in 1980, and 41 cases have been reported worldwide so far. We reported another case of a papillary adenoma with malignant

potential and reviewed the literature to deepen our understanding of the tumor.

Case Presentation

Clinical history

A 66-year-old female patient underwent a chest X-ray during the physical examination and incidentally found a mass in the lower lobe of the right lung 2 years ago. The patient was previously healthy and had no history of smoking, chest pain, dyspnea and other symptoms, but occasionally dry cough. The chest CT scan (November 17, 2018) showed an irregular soft tissue mass in the posterior basal segment of the lower lobe of the right lung, with a size of about 3.7 cm \times 3.4 cm \times 2.6 cm, with visible lobulation and clear boundary (Fig. 1 A). The patient

Junjian Feng

³Department of Medical Imaging, Luzhou People's Hospital, Jiangyang District, 646000 Luzhou, Sichuan Province, People's Republic of China



^{*}Correspondence:

^{499420064@}qq.com

¹Department of Pathology, Luzhou People's Hospital, Jiangyang District, 646000 Luzhou, Sichuan Province, People's Republic of China

²Department of Intensive Care Unit, Luzhou People's Hospital, Section 2 of Jiugu Avenue, Jiangyang District, 646000 Luzhou City, Sichuan Province, People's Republic of China

Liu et al. Diagnostic Pathology (2022) 17:81 Page 2 of 6

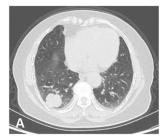

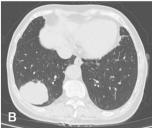

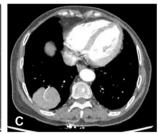

Fig. 1 The chest CT scan manifestation of the tumor. A, In 2018, the tumor was well circumscribed, lobulated, and the maximum diameter was 3.7 cm. B, In 2021, the maximum diameter of the mass was 5.5 cm, with more obvious lobulation. C, Blood vessel was visible in the arterial phase of the tumor

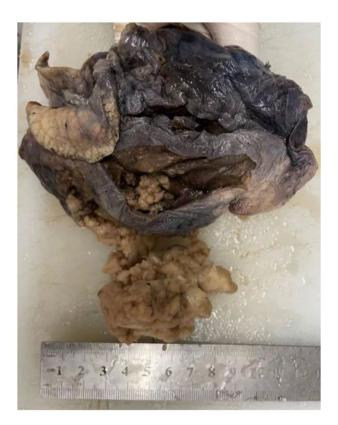

Fig. 2 Grossly, the cut surface of the tumor was gray white, solid and granular, without an envelope, and has a clear boundary with the surrounding lung tissue

did not receive treatment. On May 10, 2021, re-examination of chest CT revealed that the volume of the right lower lobe mass was larger than that in 2018, and the size was about 5.5 cm×5.2 cm×4.2 cm. The mass was well-bounded and lobulated without pleural traction (Fig. 1B). The enhanced scan showed uniform and continuous enhancement of the lesion, and the CT value of each phase was between 75HU and 85HU, and blood vessel was visible in the arterial phase of the tumor (Fig. 1 C). Bilateral hilar and mediastinal structures were clear without enlarged lymph nodes. Peripheral lung cancer was considered in imaging.

Gross features and intraoperative frozen examination

The tumor was located in the anterior segment of the upper lobe of the right lung. The surgeon removed the tumor under thoracoscopy and performed an intraoperative frozen examination. Gross examination revealed a 5.0 cm×4.5 cm×4.0 cm mass in the stump of the partially resected lung without an envelope and has a clear boundary with the surrounding lung tissue. The cut surface of the tumor was gray white, solid and granular (Fig. 2). Moreover, the granular tissue was easy to fall off when the tumor was incised. Under microscope, the alveolar epithelial cell-like tumor cells formed a wide range of papillary structures with a fibrous vascular core. The surface of the papilla was covered with a single layer of cubic to columnar epithelium, cilia were visible, and the tumor cells were slightly atypical. After discussion by all pathologists, the final intraoperative pathological diagnosis was pulmonary papillary adenoma. Due to the large tumor, wedge resection was easy to damage the lower pulmonary artery, vein and bronchial trunk, so the right lower lobe resection was performed. In order to avoid the limitation of frozen sampling leading to the upgrading of pathological diagnosis after freezing, two groups of regional lymph nodes were cleaned up.

Materials and methods

The surgical specimens were fixed in 10% buffered formalin, embedded in paraffin and serially sectioned into 4-µm-thick slices. Routine staining with hematoxylin and eosin (HE) was performed. Representative tissue blocks were also selected for immunohistochemical staining, all antibodies were purchased from Fuzhou Maixin Company. Primary antibodies included anti-CK20, CK7, TTF-1, NapsinA, Tg, P63, P40, WT-1, Ki67 and P53 antibodies.

Results

Histologic features

Histologically, the tumor was composed of branched papillae with fibrovascular core, and covering a single layer of cubic to columnar epithelium. The fibrovascular cores were infiltrated with lymphocytes, and few cores Liu et al. Diagnostic Pathology (2022) 17:81 Page 3 of 6

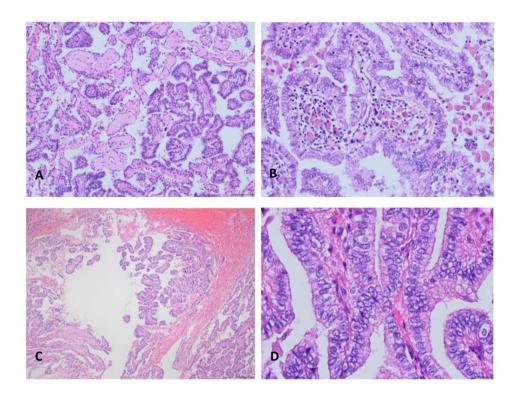

Fig. 3 Morphological features of the tumor. A, The tumor was composed of branched papillae with fibrovascular cores, and partial papillary cores hyalinized (100x). B, The fibrovascular core was infiltrated with lymphocytes and histiocytes, cilia can be seen (200x). C, The tumor protruded into the surrounding lung tissue in a mushroom-shaped without pro-fibrointerstitial reaction around (40x). D, The tumor cells were crowded and arranged pseudostratified with obvious nucleoli (400x)

hyaline degeneration. And histiocytes were present inside and outside of the papillary structures (Fig. 3 A 3B). Cilia can be seen on the luminal surface of these epithelial cells. The cytoplasm of tumor cells with uniform size was eosinophilic or clear, round or oval nucleus. Small nucleoli can be seen in the nucleus, and eosinophilic inclusion bodies can be seen in a few nuclei. No necrosis or mitosis was observed. However, the tumor locally protruded into the surrounding lung tissue in a mushroom-shaped without pro-fibrointerstitial reaction around (Fig. 3 C). In addition, the tumor cells in some areas were crowded and arranged pseudostratified with obvious nucleoli (Fig. 3D). No tumor cell metastasis was observed in regional lymph nodes.

Immunohistochemical staining

Immunohistochemical staining showed that the tumor cells were diffusely positive for NapsinA, TTF-1, and CK7 (Fig. 4 A 4B 4 C), and negative for Tg, WT-1, P63, P40, and CK20, and few cells showed a weak P53 staining. The Ki-67 proliferative index was about 6%, which was higher than 2% ~ 3% reported in the literature, and even close to 20% in hot spots (Fig. 4D). According to the morphological and immunohistochemical, we considered this to be a case of pulmonary papillary adenoma with malignant potential.

Discussion

Pulmonary papillary adenoma is a very rare benign epithelial tumor of the lung. So far, 32 cases were reported in English, 9 cases were reported in Chinese, and 1 case was added in this study. There is no conclusive conclusion about its pathogenesis. Many scholars have found that both morphology and osmophilic lamellar bodies or electron-dense particles contained in tumor cells were similar to Clara cells and type II alveolar cells [1–4], so they considered that it originated from pluripotent stem cells of bronchioloalveolar epithelium with the potential to differentiate into Clara cells and type II alveolar cells, and may undergo malignant transformation [5–8].

Patients were usually asymptomatic and most cases were discovered accidentally during physical examinations. Majority of the patients were male and ranged in age from 2 months to 78 years old. Tumors mostly occurred in the periphery of the lung and also in the hilar region [9], usually with single nodule and occasionally with multiple lesions [10]. The most common location was the lower lobe of the left lung, followed by the upper and lower lobes of the right lung. Only a few patients have a history of smoking, indicating that the occurrence of tumors was not related with smoking [11].

Under imaging examination, pulmonary papillary adenomas were mostly solitary round or spherical nodules

Liu et al. Diagnostic Pathology (2022) 17:81 Page 4 of 6

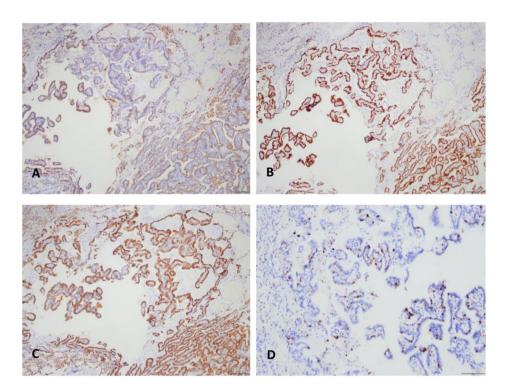

Fig. 4 Immunohistochemical staining of the tumor. A, B, C, The tumor cells were diffusely positive for NapsinA, TTF-1, and CK7 (40x). D, Ki-67 proliferative index was about 6%, and even close to 20% in hot spots (100x)

with smooth margins in the periphery of the lung. In some cases, the edges were slightly rough due to malignant transformation of tumors [7]. The lesions showed lobulation without burr sign, pleural traction or depression, and the enhancement scan showed continuous enhancement [12]. Therefore, it was difficult to differentiate from sclerosing lung cell tumor, alveolar adenoma, and early lung adenocarcinoma on imaging, and the diagnosis depended on pathological examination. In our case, a tumor was discovered in the lower lobe of the right lung in 2018, and the maximum diameter of the tumor increased by about 2 cm after 2 years of follow-up, which still had a clear boundary, but there were more lobulated and passing blood vessels. In enhanced CT scan, the lesions showed uniform continuous enhancement and lobulation, which led the radiologist to consider peripheral lung cancer.

Pathologic examination showed that the diameter of tumors ranged from 0.2 to 9.5 cm, most of which had no capsule and were clearly demarcated from surrounding lung tissues. Under the microscope, the tumor was composed of a large number of branched papillary structures with a fibrous vascular core in the center of the papilla. Lymphocytes, plasma cells and histiocytes cell infiltration and hyaline degeneration can be seen in the cores, as in our case [13]. The papilla was covered with cubic or columnar epithelium, some of which have cilia [14, 15]. The cytoplasm of most tumors was eosinophilic, a

few cells were clear and there was no mucus in the cells. The nucleus was usually arranged perpendicular to the basal surface of the cell with small nucleoli, and eosinophilic inclusions in a few nuclei [12]. The tumor cells were mild without mitosis and necrosis. When the tumor underwent malignant transformation, the cell atypia was significantly increased, and the polarity disorder, hyperchromatic nucleus, necrosis and nuclear division were easy to see [8, 16].

Because pulmonary papillary adenomas were extremely rare, pathologists did not have sufficient knowledge of the histological morphology of the tumor. In particular, it was easy to be confused with well-differentiated papillary lung adenocarcinoma, sclerosing lung cell tumor dominated by papillary structure and glandular papilloma during intraoperative frozen examination. In the literature, 2 patients underwent intraoperative frozen examination [10, 17], and 1 case was accurately diagnosed as pulmonary papillary adenoma based on its special gross appearance [17]. The diagnosis rate was low, so it is particularly important to strengthen pathologists' understanding of this tumor from the aspect of morphology.

Immunohistochemical staining showed that tumor cells were diffusely positive for TTF-1, CK7, NapsinA and other alveolar epithelial markers, and negative for CK5/6, P63 and neuroendocrine markers. Tumor cell proliferation index was usually low, about 2–3% [16], and could be as high as 25–30% when malignant transformation

Liu et al. Diagnostic Pathology (2022) 17:81 Page 5 of 6

occurred [7, 16]. However, no gene mutation related to adenocarcinoma such as EGFR, K-ras or P53 gene was found by molecular detection regardless of whether the tumor had malignant transformation [7, 9, 18].

Most tumors showed a benign process of slow growth. The treatments were mostly segmental resection or wedge resection, and a few were lobectomy [16, 19]. The patients had a good prognosis and were followed up 6 months to 10 years without recurrence and metastasis [2, 3, 10]. A few literatures reported that tumors invaded the surrounding lung tissue, visceral pleura and venules [1, 5–8, 11]. One of the patients developed acinar adenocarcinoma and micropapillary adenocarcinoma components in the same tumor after 2 years of follow-up [7], which suggested that pulmonary papillary adenoma had malignant potential and should be detected and treated early after diagnosis.

Conclusion

In summary, pulmonary papillary adenoma is an extremely rare benign epithelial tumor occurring in the periphery of the lung. The typical structure is a single layer of cubic or columnar epithelium on the surface of the papilla with a fibrous vascular core. It is easily to be confused with sclerosing lung cell tumor and well-differentiated papillary adenocarcinoma by imaging and morphology, especially during intraoperative frozen section examination and percutaneous biopsy. Therefore, it is necessary to combine the patient's clinical data, imaging examination, pathological tissue morphology and immunophenotype comprehensive judgment before diagnosis to avoid misdiagnosis and mistreatment. At present, only a few reports support that the tumor has malignant potential. However, the molecular mechanism of this tumor is unclear, and the common gene mutations of lung adenocarcinoma have not been detected in this tumor. It needs more studies to explain these questions in the future.

Abbreviations

CT Computed tomography
HE Hematoxylin and eosin
CK7 Cytokeratin7
CK20 Cytokeratin20

EGFR Epidermal growth factor receptor

Tg Thyroglobulin

TTF-1 Thyroid transcription factor 1 WT1 Wilm's tumor gene

Supplementary Information

The online version contains supplementary material available at https://doi.org/10.1186/s13000-022-01259-8.

Supplementary Material 1

Supplementary Material 2

Acknowledgements

The authors would like to thank our patient for allowing for his case to be presented.

Authors' contributions

FJJ conceived and designed the study. YM participated in the imaging evaluation of patients. LJX participated in the observation and sampling of pathological specimens. LP participated in the histopathological evaluation, performed the literature review, acquired photomicrographs and drafted manuscripts. CJQ carried out the immunohistochemical staining, and FLY evaluated it. LP gave the final histopathological diagnosis and revised the manuscript. All the authors read and approved the final manuscript.

Funding

Not applicable.

Data Availability

All data generated or analysed during this study was included in this published article.

Declarations

Ethics approval and consent to participate

Written informed consent was obtained from the patient. Ethical approval was obtained from the Ethics Committee of Luzhou People's Hospital, Jiangyang District, Luzhou 646000, Sichuan Province, People's Republic of China, in accordance with the ethical guidelines of the 1975 Declaration of Helsinki. Written informed consent was obtained from the patient for publication of this case report and any accompanying images. A copy of the written consent is available for review by the Editor in-Chief of this journal.

Competing interests

The authors declare that they have no competing interests.

Consent for publication

Written informed consent for publication was obtained from all participants.

Received: 15 November 2021 / Accepted: 4 October 2022 Published online: 13 October 2022

References

- Spencer H, Dail DH, Arneaud J. Non-invasive bronchial epithelial papillary tumors. Cancer. 1980;45(6):1486–97.
- Fantone JC, Geisinger KR, Appelman HD. Papillary adenoma of the lung with lamellar and electron dense granules. An ultrastructural study. Cancer. 1983;50(12):2839–44.
- Noguchi M, Kodama T, Shimosato Y, et al. Papillary adenoma of type 2 pneumocytes. The Am J Surg Pathol. 1986;10(2):134–9.
- Nicholson A, Tsao M, Beasley M, et al. The 2021 WHO Classification of Lung Tumors: Impact of advances since 2015. J Thorac Oncol. 2022;17(3):362–87.
- Mori M, Chiba R, Tezuka F, et al. Papillary adenoma of type II pneumocytes might have malignant potential. Virchows Arch. 1996;428(3):195–200.
- Dessy E, Braidotti P, Del Curto B, et al. Peripheral papillary tumor of type-ll pneumocytes: a rare neoplasm of undetermined malignant potential. Virchows Arch. 2000;436(3):289–95.
- Ma HF, Wang YL, Chen P, et al. Pulmonary papillary adenoma with malignant transformation: report of one case and review of the literature. Int J Clin Exp Pathol. 2020;13(4):792–8.
- Hu X, Chen Y, Ru G, et al. Cytological Features of Pulmonary Papillary Adenoma with Malignant Transformation and Literature Review. Anal Cell Pathol (Amst). 2020:2020.
- Lin XY, Han Q, Wang EH, et al. Pulmonary papillary adenoma presenting in central portion: a case report. Diagn Pathol. 2015;10(1):1–5.
- Kurotaki H, Kamata Y, Kimura M, et al. Multiple papillary adenomas of type II pneumocytes found in a 13-year-old boy with von Recklinghausen's disease. Virchows Archiv A. 1993;423(4):319–22.
- Stojšić J, Popović M, Pezzuto F, et al. Massive Relief: Papillary Adenoma of the Lung in Asymptomatic Former Smoker Patient. Diagnostics. 2020;10(11):906.

Liu et al. Diagnostic Pathology (2022) 17:81 Page 6 of 6

- Frey A, Alatassi H, Wiese TA, et al. Cytomorphologic findings and differential diagnosis of pulmonary papillary adenoma: a case report and literature review. Diagn Cytopathol. 2016;44(6):543–7.
- 13. Wang XL, Jiang GJ, Zhang XZ, et al. Pulmonary Papillary Adenoma: Report of Two Cases. J Coll Physicians Surg Pak. 2017;27(9):582–3.
- 14. Fukuda T, Ohnishi Y, Kanai I, et al. Papillary adenoma of the lung: Histological and ultrastructural findings in two cases. Pathol Int. 1992;42(1):56–61.
- Neusuess A, Claviez A, Schroeter T, et al. Synchronous detection of a pulmonary papillary adenoma and lung metastases in a patient with osteosarcoma in relapse. Med Pediatr Oncol. 2002;38(2):125–7.
- Zhou P, Yu W, Wang L, et al. Retrospective study of clinical and pathologic features of pulmonary papillary adenoma: A rare tumor and 15 cases report. Medicine. 2020;99(44).
- 17. Nakano T, Yokose T, Hasegawa C, et al. Papillary adenoma of the lung with a peculiar raw macroscopic feature. Pathol Int. 2011;61(8):475–80.
- Cornejo KM, Shi M, Akalin A, et al. Pulmonary papillary adenoma: a case report and review of the literature. J Bronchol Interv Pulmonol. 2013;20(1):52–7.
- 19. Choi IH, Han J, Moon JW, et al. A rare case of pulmonary papillary adenoma in old aged woman: a brief case report. Korean J Pathol. 2014;48(1):66–8.

Publisher's Note

Springer Nature remains neutral with regard to jurisdictional claims in published maps and institutional affiliations.